

## Editor

Roger J Hall

## Deputy Editor

David Lefroy

## Commissioning Editor

Iain Simpson

## Series Editor, Education in Heart

Peter Mills

## Associate Editors

Adrian P Banning, Eric Butchart, Keith Channon, Filippo Crea, David Crossman, John L Gibbs, Bernard Jung, Theresa A McDonagh, Andreas Mügge, Petros Nihoyannopoulos, Catherine M Otto

## International Advisory Board

Christopher Acar (France)	Barry Maron (USA)
Felicita Andreotti (Italy)	Thomas Marwick (Australia)
Fause Attie (Mexico)	William McKenna (UK)
Philip Aylward (Australia)	John McMurray (UK)
Peder Bagger (UK)	Bernhard Meier (Switzerland)
Suman Bhandari (India)	Neil Moat (UK)
Gary Baxter (UK)	Jean-Luc Monin (France)
George Beller (USA)	Michael Mullen (UK)
Martin Bennett (UK)	Brad Munt (Canada)
Javier Bermejo (Spain)	Andrew Murday (UK)
Michael Burch (UK)	Stefan Neubauer (UK)
Paolo Camici (UK)	David Newby (UK)
David Celermajer (New Zealand)	Chris Newman (UK)
Keith Channon (UK)	Sunil Ohri (UK)
Alfred Cheng (Singapore)	Dudley Pennell (UK)
Andrew Clark (UK)	Philippe Pibarot (Canada)
Jacques Clementy (France)	Michael Picard (USA)
Stuart Cobbe (UK)	Bernard Prendergast (UK)
Lawrence Cohen (USA)	Prakash Punjabi (UK)
Stuart Connolly (Canada)	Shahbudin Rahimtoola (USA)
Martin Cowie (UK)	Margaret Redfield (USA)
Nicolas Danchin (France)	Simon Redwood (UK)
Carlo di Mario (UK)	David Sahn (USA)
Maurice Enriquez-Sarano (USA)	John Sanderson (Hong Kong)
Jean-Noel Fabiani (France)	James Scott (UK)
Peter Fitzgerald (USA)	Udo Sechtem (Germany)
Keith Fox (UK)	Ajay Shah (UK)
R J Gibbons (USA)	Man-Fai Shiu (UK)
Paul Grayburn (USA)	L David R Smith (UK)
Julian Gunn (UK)	Jordi Soler-Soler (Spain)
Axel Haverich (Germany)	Giuseppe Specchia (Italy)
Gerd Heusch (Germany)	Martin St John Sutton (USA)
Pierre Jais (France)	Christodoulos Stefanadis (Greece)
Karl Karsch (UK)	William Stevenson (USA)
Juan Carlos Kaski (UK)	Kenneth Taylor (UK)
Sanjiv Kaul (USA)	James Thomas (USA)
Bernard Keavney (UK)	Adam Timmis (UK)
Bruce Keogh (UK)	Eric Topol (USA)
Robert Kloner (USA)	Pilar Tornos (Spain)
Cornelius Kluft (Netherlands)	Dimitris Tousoulis (Greece)
Michel Komajda (France)	Alec Vahanian (France)
Chim Choy Lang (Malaysia)	Panos Vardas (Greece)
Gaetano A Lanza (Italy)	Sami Viskin (Israel)
Christophe Leclercq (France)	Cees Visser (Netherlands)
Malcolm Legget (New Zealand)	Nozomi Watanabe (Japan)
Gregory Lip (UK)	Hugh Watkins (UK)
Peter Ludman (UK)	Gary Webb (Canada)
Thomas Luscher (Switzerland)	Sylvan Lee Weinberg (USA)
Philip MacCarthy (UK)	Harvey White (New Zealand)
Aldo Maggioni (Italy)	William Wijns (Belgium)
	Junichi Yoshikawa (Japan)
	Editor: <i>British Medical Journal</i>

## Instructions to authors

All papers must be submitted via BenchPress at <http://submit-heart.bmjournals.com/>

## Subscription information

See p iv

## Copyright

© 2006 BMJ Publishing Group and British Cardiac Society. All rights reserved; no part of this publication may be reproduced, stored in a retrieval system, or transmitted in any form or by any means, electronic, mechanical, photocopying, recording, or otherwise without prior permission. Authors are required to grant *Heart* an exclusive licence to publish; further details available online at [www.heartjnl.com/misc/ifora.shtml](http://www.heartjnl.com/misc/ifora.shtml)

- Heart* is published by BMJ Publishing Group, typeset by The Charlesworth Group, and printed in UK on acid-free paper by Unwin Brothers, Woking
- Periodicals postage paid, Rahway, NJ. Postmaster: send address changes to: *Heart*, c/o Mercury Airfreight International Ltd, 365 Blair Road, Avenel, NJ 07001, USA



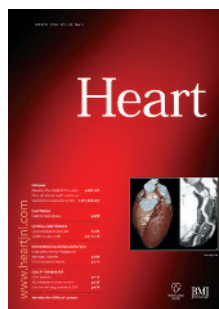

## Editorials

- 289 Mitral valve reconstruction in the presence of infection *S A Livesey*
- 291 The National Service Framework: six years on *R H Swanton*
- 293 Impact of health care initiatives on outcomes of acute coronary syndromes *M Moscucci, D Share*

## Heart review

- 296 Diabetic heart disease *T H Marwick*

## Cardiovascular medicine

- 301 Impact of the National Service Framework for coronary heart disease on treatment and outcome of patients with acute coronary syndromes *J J Graham, A Timmis, J Cooper, S Ramdany, A Deaner, K Ranjadayalan, C Knight*
- 307 By neglecting deprivation, cardiovascular risk scoring will exacerbate social gradients in disease *H Tunstall-Pedoe, M Woodward, for the SIGN group on risk estimation*
- 311 Demographic and temporal trends in out of hospital sudden cardiac death in Belfast *M J Moore, B M Glover, C J McCann, N A Cromie, P Ferguson, D C Catney, F Kee, A A J Adgey*
- 316 Sudden adult death syndrome and other non-ischaemic causes of sudden cardiac death *A Fabre, M N Sheppard*
- 321 Carboxyhaemoglobin concentration, smoking habit, and mortality in 25 years in the Renfrew/Paisley prospective cohort study *C L Hart, G Davey Smith, D J Hole, V M Hawthorne*
- 325 Enhanced vagal modulation and exercise induced ischaemia of the inferoposterior myocardium *T Kawasaki, A Azuma, T Kuribayashi, T Taniguchi, S Asada, T Kamitani, S Kawasaki, H Matsubara, H Sugihara*
- 331 Effect of a community heart failure clinic on uptake of  $\beta$  blockers by patients with obstructive airways disease and heart failure *R J Shelton, A S Rigby, J G F Cleland, A L Clark*
- 337 Compliance with and effectiveness of adaptive servoventilation versus continuous positive airway pressure in the treatment of Cheyne-Stokes respiration in heart failure over a six month period *C Philippe, M Stoica-Herman, X Drouot, B Raffestin, P Escourrou, L Hittinger, P-L Michel, S Rouault, M-P d'Ortho*
- 343 Non-invasive evaluation of the myocardial substrate of cardiac amyloidosis by gadolinium cardiac magnetic resonance *E Perugini, C Rapezzi, T Piva, O Leone, L Bacchi-Reggiani, L Riva, F Salvi, L Lovato, A Branzi, R Fattori*



[www.publicationethics.org.uk](http://www.publicationethics.org.uk)

This journal is a member of and subscribes to the principles of the Committee on Publication Ethics

350 Usefulness of myocardial parametric imaging to evaluate myocardial viability in experimental and in clinical studies  
*G Korosoglou, A Hansen, R Bekeredjian, A Filusch, S Hardt, D Wolf, D Schellberg, H A Katus, H Kuecherer*

357 Coronary microvascular dysfunction in male patients with Anderson-Fabry disease and the effect of treatment with  $\alpha$ -galactosidase A  
*P M Elliott, H Kindler, J S Shah, B Sachdev, O E Rimoldi, R Thaman, M T Tome, W J McKenna, P Lee, P G Camici*

361 Mitral valve repair for active culture positive infective endocarditis  
*G Doukas, M Oc, C Alexiou, A W Sosnowski, N J Samani, T J Spyt*

## Interventional cardiology and surgery

364 Staged surgical management of hypoplastic left heart syndrome: a single institution 12 year experience  
*S P McGuirk, M Griselli, O F Stumper, E M Rumball, P Miller, R Dhillon, J V de Giovanni, J G Wright, D J Barron, W J Brawn*

371 Treatment of bifurcation lesions with two stents: one year angiographic and clinical follow up of crush versus T stenting  
*L Ge, I Iakovou, J Cosgrave, P Agostoni, F Airolidi, G M Sangiorgi, I Michev, A Chieffo, M Montorfano, M Carlino, N Corvaja, A Colombo*

377 PAI-1 and homocysteine, but not lipoprotein (a) and thrombophilic polymorphisms, are independently associated with the occurrence of major adverse cardiac events after successful coronary stenting  
*R Marcucci, D Brogi, F Sofi, C Giglioli, S Valente, A Alessandrello Liotta, M Lenti, A M Gori, D Prisco, R Abbate, G F Gensini*

## Congenital heart disease

382 Echocardiographic assessment of conjoined twins  
*R E Andrews, C J McMahon, R W M Yates, S Cullen, M R de Leval, E M Kiely, L Spitz, I D Sullivan*

## Basic research

388 Coronary artery remodelling is related to plaque composition  
*G A Rodriguez-Granillo, P W Serruys, H M Garcia-Garcia, J Aoki, M Valgimigli, C A G van Mieghem, E McFadden, P P T de Jaegere, P de Feyter*

## Scientific letters

392 Variant form of the acute apical ballooning syndrome (takotsubo cardiomyopathy): observations on a novel entity  
*D Haghi,*

*T Papavassiliu, S Flüchter, J J Kaden, T Pörner, M Borggrete, T Suselbeck*

395 The connexin 37 gene polymorphism and coronary artery disease in Ireland  
*P G Horan, A R Allen, C C Patterson, M S Spence, P G McGlinchey, P P McKeown*

397 Differential value of left atrial systolic and diastolic volumes as independent predictors of congestive heart failure or early death in acute myocardial infarction  
*M S Feinberg, V Boyko, J Leor, R Kuperstein, A Sagie, H Hod, S Matetzky, S Behar, E Schwammenthal*

399 Patterns of myocardial inflammation and scarring in sarcoidosis as assessed by cardiovascular magnetic resonance  
*J Schulz-Menger, R Wassmuth, H Abdel-Aty, I Siegel, A Franke, R Dietz, M G Friedrich*

401 Predictive value of plasma brain natriuretic peptide for cardiac outcome after vascular surgery  
*C Berry, D Kingsmore, S Gibson, D Hole, J J Morton, D Byrne, H J Dargie*

403 Exercise stress testing as a predictor of progression of early chronic Chagas heart disease  
*R Viotti, C Vigliano, B Lococo, M Petti, G Bertocchi, F De Cecco, M G Alvarez, S Laucella, A Armenti*

405 Familial dilated cardiomyopathy: assessment of left ventricular systolic and diastolic function using Doppler tissue imaging in asymptomatic relatives with left ventricular enlargement  
*Y Matsumura, P M Elliott, N G Mahon, M S Virdee, Y Doi, W J McKenna*

407 Prospective validation of phased array intracardiac echocardiography for the assessment of atrial mechanical function during catheter ablation of atrial fibrillation  
*M Rotter, P Sanders, P Jais, M Hocini, Y Takahashi, L-F Hsu, F Sacher, T Rostock, M Haissaguerre*

## Education in Heart

410 Percutaneous coronary interventions with drug eluting stents for diabetic patients  
*Ricardo Seabra-Gomes*

420 The left ventricle in aortic stenosis: evidence for the use of ACE inhibitors  
*John Chambers*

424 Echocardiographic methods to select candidates for cardiac resynchronisation therapy  
*Frank A Flachskampf, Jens-Uwe Voigt*

## JournalScan

430 Cardiovascular highlights from non-cardiology journals

## Miscellanea

- .....
- 295 Stamps in cardiology: Diabetes  
*M K Davies, A Hollman*
- 300 Images in cardiology: The coronary  
"echo-stenotic" reflex *M Fineschi,  
G Sinicropi, T Gori*
- 306 Images in cardiology: Intimal  
angiosarcoma of the descending aorta as  
an unusual cause of severe upper extremity  
hypertension *J-Y Kim, B-C Chang, J-W Ha*
- 310 Images in cardiology: Shotgun stenting of  
the left main coronary artery bifurcation  
*S Brett, J Gunn*
- 315 Images in cardiology: Needle embolism in  
an intravenous drug user *G S Low,  
N P Jenkins, B D Prendergast*
- 320 Images in cardiology: Left subclavian  
artery and left anterior descending  
coronary artery stenoses: obstacles to the  
left internal mammary artery *S Patel,  
J Coltart, T Sabharwal*
- 330 Images in cardiology: Left coronal ostium  
to right atrium fistula causing right  
ventricular failure and pulmonary  
hypertension *M Yoda, K Minami,  
R Koerfer*
- 336 From BMJ Journals
- 342 Images in cardiology: Angina from a right  
coronary artery to right atrial fistula  
*P Barlis, P Calafiore, D O'Donnell*
- 349 Images in cardiology: Hypertrophic  
cardiomyopathy and left ventricular  
hypertrabeculation: evidence for an  
overlapping phenotype *A A Pantazis,  
S K Kohli, P M Elliott*
- 356 Images in cardiology: Post-infarct rupture  
of the membranous ventricular septum  
complicated by left atrial dissection  
*E W M Kirsch, E Vermes, D Y Loisanse*
- 360 Images in cardiology: Aortopulmonary  
fistula in an acute aortic syndrome  
*A Revilla, J A San Román,  
F Fernández-Avilés*
- 394 Images in cardiology: Spontaneous  
dissection of the left main coronary artery  
in a patient with Osler-Weber-Rendu  
disease *C A G V Mieghem, J M R Ligthart,  
F Cademartiri*
- 400 Web Top 10
- 404 Images in cardiology: The "butterfly" sign  
of the undilatable lesion *T Raina, J Gunn*
- 409 Images in cardiology: Optical coherence  
tomography imaging of thrombus  
protrusion through stent struts after stenting  
in acute coronary syndrome *V Y Lim,  
L Buellfeld, E Grube*



This logo indicates an article  
that was published online  
first ahead of print